

3. Betencourt SL, Martínez-Jiménez S, Rossi SE, Truong MT, Jorge Carrillo J, Erasmus JJ. Lipoid pneumonia: spectrum of clinical and radiological manifestations. *AJR Am Roentgenol.* 2010;194:103–9.
4. Kulhawick D, Walecky J. Toxic lung injury in a patient addicted to “legal highs” – case study. *Pol J Radiol.* 2015;80:62–6.
5. Marchiori E, Zanetti G, Mano CM, Irion KL, Daltro PA, Hochegger B. Lipoid pneumonia in 53 patients after aspiration of mineral oil: comparison of high-resolution computed tomography findings in adults and children. *J Comput Assist Tomogr.* 2010;34:9–12.

Gaetano Rea,* Francesco Lassandro, Tullio Valente

Servicio de Radiología, Hospital Monaldi, Nápoles, Italy

* Corresponding author.

E-mail address: gaetano.rea71@gmail.com (G. Rea).

Life-Threatening Hemoptysis Secondary to Rasmussen's Aneurysm in an HIV Patient[☆]



Hemoptisis amenazante secundaria a aneurisma de Rasmussen en paciente VIH

To the Editor:

Life-threatening hemoptysis is a medical emergency defined as the expectoration of over 250 ml blood in a 24-h period. If left untreated, mortality is 80%. Most cases originate in hypertrophic bronchial arteries. However, a small percentage of life-threatening hemoptysis occurs in pulmonary arteries weakened by infectious processes caused by mycobacteria or fungi.^{1,2}

We report the case of a 55-year-old man with advanced human immunodeficiency virus infection (stage C3), smoker and former intravenous drug user, who presented at our hospital with life-threatening hemoptysis, hypotension and tachycardia. In addition to emphysema phenotype chronic obstructive lung disease and hepatitis C-related liver cirrhosis, he had had multiple lung infections caused by unusual pathogens (*Pneumocystis jirovecii*, non-tuberculous mycobacteria, semi-invasive aspergillosis, etc.) that were treated, although treatment adherence was poor. A chest computed tomography (CT) angiography was performed, showing an aneurysm 1 cm in diameter in the subsegmentary pulmonary artery of the right lower lobe (Fig. 1) and signs of ipsilateral pulmonary hemorrhage (Fig. 1C), associated with a Rasmussen's aneurysm. In view of the patient's hemodynamic instability, an

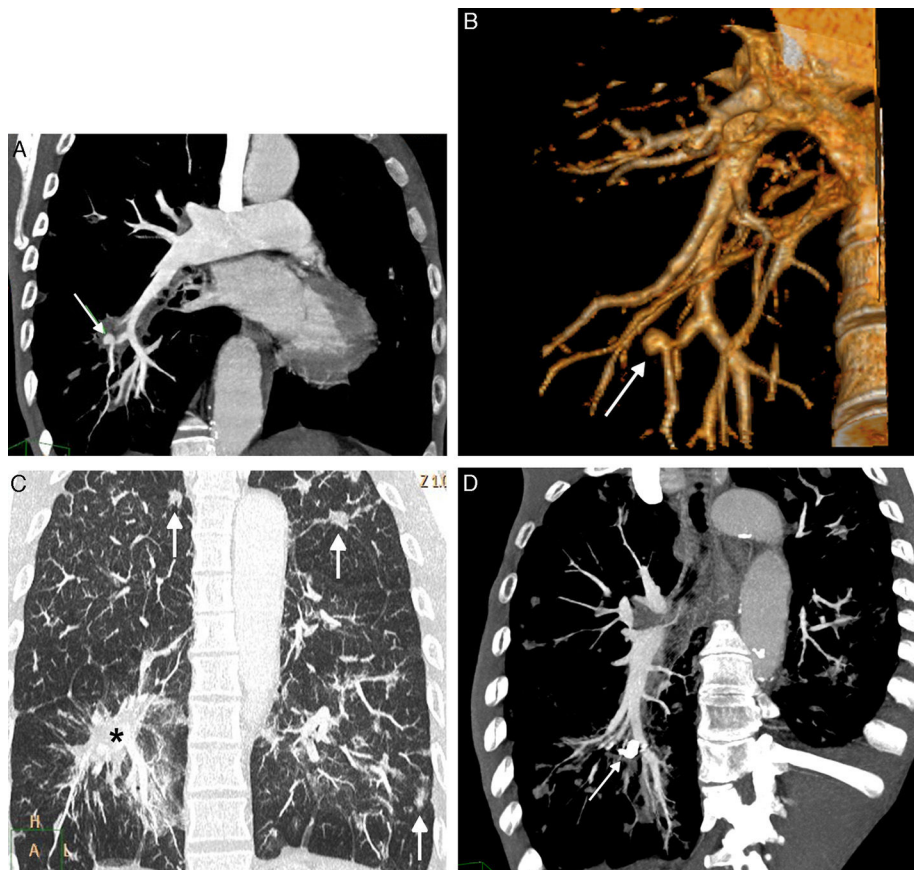

Fig. 1. (A) Coronal maximum intensity projection (MIP) CT reconstruction, showing a Rasmussen's aneurysm (arrow) on a subsegmentary branch of the right lower lobe artery. (B) CT volumetric reconstruction (3D or volume rendering) confirming Rasmussen's aneurysm (arrow). (C) Coronal MIP CT reconstruction (pulmonary parenchyma window) showing signs of lung hemorrhage (asterisk) and bilateral residual infectious parenchymal opacities (arrows). (D) Coronal oblique MIP CT reconstruction after embolization showing embolization material (coil) occluding the Rasmussen's aneurysm (arrow).

[☆] Please cite this article as: Oriol AJ, Ayala Carbonero AM, Sarasúa LG. Hemoptisis amenazante secundaria a aneurisma de Rasmussen en paciente VIH. *Arch Bronconeumol.* 2016;52:439–440.

angiogram with selective embolization of the aneurysm was performed, achieving complete occlusion of the lesion (Fig. 1D) and immediate resolution of hemoptysis. No dilation of the bronchial arteries or extravasation of contrast medium from these vessels was observed.

Rasmussen's aneurysm is an uncommon severe complication of pulmonary tuberculosis, with a prevalence of less than 5%. If it ruptures, mortality is over 50%.³ Although this complication was first described in 1868 by Fritz Valdemar Rasmussen in patients with tuberculous cavities and hemoptysis, the term "Rasmussen's aneurysm" nowadays has a wider meaning, and includes aneurysm or pseudoaneurysm of the pulmonary arteries in the context of diseases involving destruction of the pulmonary parenchyma.⁴ These diseases cause progressive weakening of the arterial wall, as the adventitia and media layers are replaced by granulation tissue and fibrin, resulting in thinning of the vessel wall and the risk of pseudoaneurysm formation. CT-angiography is the diagnostic test of choice in patients with hemoptysis: it provides anatomical information on the Rasmussen's aneurysm and the underlying causes and guides the interventional radiologist precisely toward the aneurysm, while simultaneously studying the bronchial arteries.⁵ During a chest CT-angiography in patients with hemoptysis, radiologists must observe not only the systemic circulation, but also the pulmonary arteries, particularly in patients with a history of destructive lung diseases. Failure to do so may prevent detection of a Rasmussen's aneurysm, and if the patient finally undergoes an angiogram for treatment of their hemoptysis, the result may be unnecessary embolization of the systemic arteries.

Our case is of interest because, while our patient did not have a history of tuberculosis, the cause of his life-threatening hemoptysis was a Rasmussen's aneurysm associated with his previous history of lung infections.

References

- Hurt K, Bilton D. Haemoptysis: diagnosis and treatment. *Acute Med.* 2012;11:39–45.
- Khalil A, Parrot A, Nedelcu C, Fartoukh M, Marsault C, Carette MF. Severe hemoptysis of pulmonary arterial origin: signs and role of multidetector row CT angiography. *Chest.* 2008;133:212–9.
- Syed M, Irby J. Airway management of ruptured pulmonary artery Rasmussen aneurysm and massive hemoptysis. *BMC Res Notes.* 2015;8:346.
- Nguyen ET, Silva CI, Seely JM, Chong S, Lee KS, Müller N. Pulmonary artery aneurysms and pseudoaneurysms in adults: findings at CT and radiography. *Am J Roentgenol.* 2007;188:W126–34.
- Noë GD, Jaffé SM, Molan MP. CT and CT angiography in massive haemoptysis with emphasis on pre-embolization assessment. *Clin Radiol.* 2011;66:869–75.

Ana Jaureguizar Oriol,^{a,*} Ana María Ayala Carbonero,^b
Luis Gorospe Sarasúa^b

^a Servicio de Neumología, Hospital Universitario Ramón y Cajal, Madrid, Spain

^b Servicio de Radiodiagnóstico, Hospital Universitario Ramón y Cajal, Madrid, Spain

* Corresponding author.

E-mail address: anajaureguizaroriol@gmail.com

(A. Jaureguizar Oriol).

Microdebrider Bronchoscopy for Resection of Metal Stent Granulomas[☆]



Resección de granulomas en prótesis metálica con microdebridador broncoscópico

To the Editor,

We have had the opportunity to use a new instrument¹ for the mechanical endoscopic resection of the trachea in a patient with special characteristics. We found the experience interesting and would like to describe the procedure.

The patient was a 77-year-old man with arterial hypertension and diabetes, chronic obstructive pulmonary disease, severe heart disease, and atrial fibrillation managed with a pacemaker. He underwent bilobectomy of the right middle and lower lung lobes in 2006 due to lung cancer. In 2011 a new epidermoid carcinoma was detected in the trachea, which we treated with laser endoscope and metal stent (Ultraflex[®]) measuring 18 × 40 mm². He subsequently received chemo- and radiotherapy. In March 2014, the patient had to undergo bronchoscopic interventionism to resect granulomas in the distal end of the prosthesis which were occluding over 75% of the lumen. We mechanically resected these granulomas using the Straightshot[®] M4 Microdebrider (37 cm in length and 4 mm in diameter, with a 15° angulated tip), via a rigid tracheoscope (Efer-Dumon[®]) 13.20 mm in diameter. The intervention lasted 35 min, and the post-operative period was incident-free. To date, August 2015, the patient continues in follow-up with no relapse (Fig. 1).

[☆] Please cite this article as: Páez Codeso FM, Dorado Galindo A, Simó Pólit J. Resección de granulomas en prótesis metálica con microdebridador broncoscópico. *Arch Bronconeumol.* 2016;52:440–441.

This instrument, which is very familiar in eye, nose and throat surgery and in interventions of the base of the skull, has rarely been used in lower airway procedures. It consists basically of a revolving tip connected to a control panel. Its advantages include very rapid tissue dissection; it aspirates as it cuts, keeping the surgical field clear most of the time, so the anesthetist can provide the fraction of inspiratory oxygen (FiO₂) required by the patient. Several different attachments are marketed allow larger or smaller resections depending on the size of the lesion, the required precision, and Skimmer[®] Blade cutting mode. The device also includes a serrated, 2.9 mm or 4 mm diameter TriCut[®] Blade rotating tip.

Rotation speed is controlled manually or by a pedal (1500–5000 rpm). Drawbacks include its length, which at 37 cm



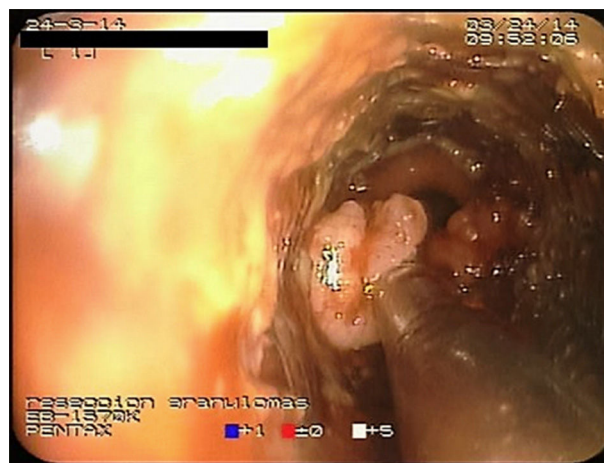

Fig. 1. Microdebrider tip resecting a granuloma in the distal end of the metal prosthesis.