

## Cerebral Air Embolism After CT-guided Lung Biopsy: A Case of Early Diagnosis and Successful Treatment



### *Embolismo aéreo cerebral tras una biopsia pulmonar guiada por CT: un caso de diagnóstico temprano y tratamiento exitoso*

Dear Editor:

Systemic air embolism (SAE) is the rarest and most unpredictable complication of CT-guided lung biopsy, with an estimated incidence of 0.061–0.21%.<sup>1</sup> It may occur due to the formation of a transient broncho-venous fistula after needle penetration of the lung or inadvertent puncture of a pulmonary vein; furthermore, air can reach the venous circulation through the pulmonary microvasculature.<sup>2–4</sup> We report a case of cerebral air embolism after CT-guided lung biopsy, diagnosed according to the Hare et al.<sup>5</sup> algorithm (Table 1) and treated in a hospital setting without a hyperbaric chamber. The outcome was positive, and the patient was discharged without permanent sequelae.

A 36 years old woman affected by Chron's Disease and Hodgkin Lymphoma, treated with allogeneic transplant, came to our attention for CT-guided biopsy of an FDG/PET-positive pulmonary nodule located in the right upper lobe, suspicious for lymphoma relapse (Fig. 1A).

After obtaining the informed consent and under local anesthesia, an 18-gauge Tru-Cut core biopsy needle (Argon Medical Devices, USA) was inserted under fluoroscopy-CT guidance through the right pectoral muscles. A specimen of the lesion was collected in a single shot (Fig. 1B). Immediately after needle removal, the patient experienced hemoptysis and had a tonic-clonic seizure. Accord-

**Table 1**

An algorithm for the recognition and early management of suspected systemic arterial air embolism post-lung biopsy (by Hare et al. *Clin Radiol.* 2011 Jul; 66(7) 589–596).



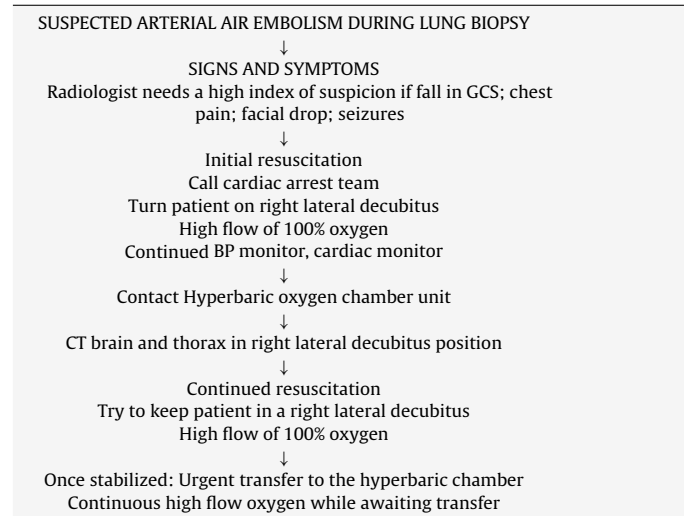

ing to the abovementioned algorithm, the cardiac arrest team was called, 100% oxygen supply was started and both chest and brain CT were performed, 19 min after lung puncture. The brain CT showed mild cerebral edema and the presence of bilateral intracranial air, mainly located in the right frontal and parietal lobes, suggesting SAE (Fig. 1C). The patient was then moved to the right lateral decubitus and high flow oxygen was continued during its transfer to the intensive care unit. Neurological assessment scored 8 points



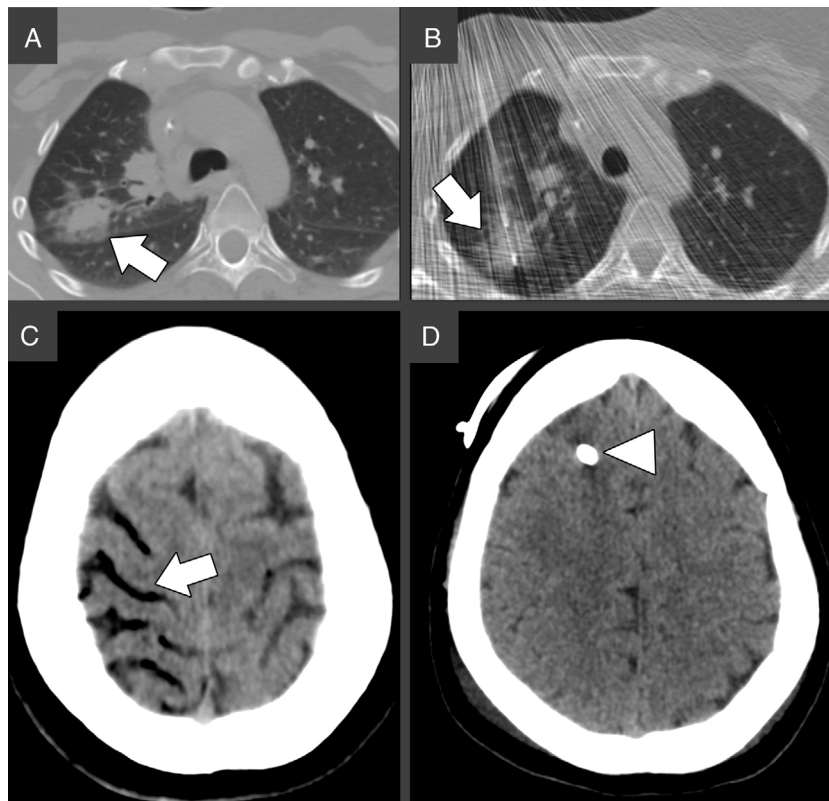

**Fig. 1.** (A) Chest CT prior biopsy. The white arrow indicates the target lesion in the right upper lobe, in close proximity to the main fissure. (B) Chest CT during the biopsy. An 18-gauge Tru-Cut needle is successfully advanced through the target nodule under continuous CT-fluoroscopy guidance, as indicated by the white arrow. (C) Brain CT 19 min after the biopsy. The white arrows indicate air in the right superior frontal, precentral, central (A) and superior temporal (B) sulci, consistent with cerebral venous air embolism. (D) Brain CT 3 days after biopsy showing complete resorption of the air bubbles. The white arrowhead indicates the external ventricular derivation.

in the Glasgow Coma Scale (Eyes = 2, Verbal = 2, Motor = 4), which prompted the placement of an external ventricular derivation to control the intracranial pressure. A drug-induced coma was maintained for 48 h. Upon awakening, the patient's vitals normalized, and the neurological deficits improved. The brain CT performed 3 days after the biopsy, showed complete resorption of the cerebral air bubbles and normal permeability of the main intracranial venous sinuses. She was discharged 10 days later, after complete recovery.

The pulmonary biopsy was positive for secondary localization of lymphoma and the patient died 8 months later due to graft-versus-host disease.

In this report, we showed how the use of the Hare et al. algorithm enabled a rapid diagnosis and quickened the decision-making treatment process. Our experience is limited to this single case; it is, however, important by virtue of cerebral SAE rarity and its life-threatening characteristics. In fact, most SAE reports describe cardiac and respiratory symptoms,<sup>6</sup> whereas only a few describe neurological manifestations. As reported by Kim et al., even simple needle insertion into the chest wall can cause air to flow through the pulmonary venous circulation thus, piercing the lung parenchyma may not be the only maneuver at risk for SAE.<sup>7</sup>

Our treatment course deviated from the recommendations previously described due to the absence of a hyperbaric chamber in our hospital and to the placement of a ventricular derivation, never reported before to treat SAE (Fig. 1D). This choice proved successful. It is in fact known that many forms of acute brain injury benefit from cerebrospinal fluid diversion and the continuous monitoring of intracranial pressure provided by the insertion of an external ventricular derivation which is one of the lifesaving procedures in the neurologic intensive care unit.<sup>8</sup>

In conclusion, physicians performing lung biopsies should be aware of the unpredictable manifestations of SAE and mindful of the usefulness of an emergency algorithm for its management.

## Acknowledgments

The authors wish to thank all the colleagues who contributed to the care of this patient, particularly Dr. Federico Barra for the brilliant management of the acute phase and Dr. Simona Marcheselli for the neurological assessment throughout the observation.

## Bibliografía

1. Tomiyama N, Yasuhara Y, Nakajima Y, Adachi S, Arai Y, Kusumoto M, et al. CT-guided needle biopsy of lung lesions: a survey of severe complication based on 9783 biopsies in Japan. *Eur J Radiol.* 2006;59:60–4.
2. Westcott JL. Air embolism complicating percutaneous needle biopsy of the lung. *Chest.* 1973;63:108–10.
3. Aberle DR, Gamsu G, Golden JA. Fatal systemic arterial air embolism following lung needle aspiration. *Radiology.* 1987;165:351–3.
4. Dietrich A, Vargas A, Smith DE, Domenech A. Intraventricular air embolism complicating computed tomography-guided pulmonary aspiration biopsy. *Arch Bronconeumol.* 2017;53:348–9.
5. Hare SS, Gupta A, Goncalves ATC, Souza CA, Matzinger F, Seely JM. Systemic arterial air embolism after percutaneous lung biopsy. *Clin Radiol.* 2011;66:589–96.
6. Fiore L, Frenk NE, Martins GLP, Viana PCC, de Menezes MR. Systemic air embolism after percutaneous lung biopsy: a manageable complication. *J Radiol Case Rep.* 2017;11:6–14.
7. Kim SI, Kwak HJ, Moon J-Y, Kim S-H, Kim TH, Sohn JW, et al. Cerebral air embolism following pigtail catheter insertion for pleural fluid drainage. *Tuberc Respir Dis (Seoul).* 2013;74:286–90.
8. Muralidharan R. External ventricular drains: management and complications. *Surg Neurol Int.* 2015;6 Suppl. 6:S271–4.

Francesca Piccoli<sup>a</sup>, Ezio Lanza<sup>b,\*</sup>, Romano Fabio Lutman<sup>b</sup>

<sup>a</sup> *Humanitas University, Pieve Emanuele, MI, Italy*

<sup>b</sup> *Humanitas Clinical and Research Center – IRCCS, Rozzano, MI, Italy*

\* Corresponding author.

E-mail address: [eziolanza@gmail.com](mailto:eziolanza@gmail.com) (E. Lanza).

<https://doi.org/10.1016/j.arbres.2019.04.003>

0300-2896/

© 2019 SEPAR. Published by Elsevier España, S.L.U. All rights reserved.

## Linfoepitelioma-like primario pulmonar en paciente no asiático



### Primary Pulmonary Lymphoepithelioma-Like Carcinoma in a Non-Asian Patient

Estimado Director:

El linfoepitelioma es un carcinoma indiferenciado que se caracteriza por una infiltración del estroma debido a la presencia de células epiteliales atípicas, asociadas a un denso infiltrado inflamatorio benigno reactivo, rico en linfocitos y células plasmáticas<sup>1</sup>. La gran mayoría de casos se localizan en la nasofaringe y de forma característica se presentan en pacientes asiáticos habiéndose sugerido una asociación etiopatogénica con el virus de Epstein-Barr (VEB). Cuando el linfoepitelioma afecta a otras localizaciones anatómicas (mayoritariamente glándulas salivales, parótida o timo) se denomina carcinoma linfoepitelioma-like<sup>2-7</sup>.

Presentamos el caso de un varón caucásico de 66 años exfumador de 22 paquetes/año con antecedentes de enfermedad pulmonar obstructiva crónica (EPOC) GOLD 2 A no tratada. A raíz

del cuadro de tos persistente de varias semanas de evolución se realizó una tomografía computarizada (TC) que evidenció una condensación irregular en el lóbulo medio (LM), múltiples nódulos pulmonares bilaterales y adenopatías hiliares y mediastínicas bilaterales de tamaño significativo junto con la presencia de moderado derrame pericárdico. En la analítica sanguínea únicamente destacaba un aumento de CYFRA 21.1 (27,5 ng/ml) y de enolasa neuronal específica (50 ng/ml). Una tomografía por emisión de positrones (PET) mostró un aumento de captación de <sup>18</sup>F-fluorodesoxiglucosa tanto en la consolidación del LM, como en las adenopatías mediastínicas e hiliares y los nódulos pulmonares referidos en la TC.

La fibrobroncoscopia realizada antes del PET objetivó una mucosa engrosada e irregular sugestiva de infiltración neoplásica en la entrada del bronquio lobar medio. Las muestras de biopsia obtenidas (fig. 1) confirmaron el diagnóstico de carcinoma pulmonar tipo linfoepitelioma-like. Se realizó una valoración por el servicio de otorrinolaringología que descartó la presencia de un linfoepitelioma primario de nasofaringe. Tres semanas después de la primera visita, el paciente fue remitido al servicio de oncología médica con el diagnóstico de carcinoma pulmonar