

intrabronchial tumor.⁴ Some endobronchial hamartomas presented with symptoms and findings of airway obstruction that resembled bronchogenic carcinoma. Like our case, most of them originated from a larger bronchi, growing into the lumen and obstructing the airway.⁴ The management of these tumors by endobronchial interventions can be diagnostic and therapeutic in a same session. Heat-based methods like laser or argon plasma coagulation are recommended for endobronchial hamartomas, especially in symptomatic patients.^{4,5} Early removal of these tumors is important before the occurrence of parenchymal findings. Therefore, bronchoscopic interventional approach for endobronchial hamartomas not only controls symptoms but also can might avoid the need for thoracotomy. Surgical therapy should be reserved for cases where the hamartomas cannot be approached by endoscopy. In our case, our patient benefited from endobronchial treatment due to the location of the lesion and surgery was avoided.

Bibliografía

- Albrecht E. Ueber hamartoma. Verh Dtsch Ges Pathol. 1904;7:153.
- Suzuki N, Ohno S, Ishii Y, Kitamura S. Peripheral intrapulmonary hamartoma accompanied by a similar endotracheal lesion. Chest. 1994;106:1291-3.



NUT Midline Carcinoma in the Mediastinum in a Ten-Year-Old Boy

Carcinoma de la línea media NUT en el mediastino en un niño de 10 años

Dear Director:

Nuclear protein in testis (NUT) midline carcinoma (NMC) is an exceedingly rare malignant tumor with poorly epithelial differentiation which mostly affected children and young adults. It has several synonyms: t(15;19) carcinoma, aggressive t(15;19)-positive carcinoma, midline lethal carcinoma, midline carcinoma with NUT rearrangement, and BET-rearranged (promodomain and extra-terminal) carcinoma.¹ The most common location is head and neck region, thorax, and mediastinum. The highly aggressive clinical course, unique pathological feature and exclusive genetic alteration with the rearrangement of NUT gene makes it different from other tumors. Herein, we report a case of NMC.

A ten-year-old boy presented to our hospital with the complaints of fever and coughing for more than one month. The child was diagnosed with pneumonia and administered antibiotic therapy for fifteen days in local hospital. The treatment protocol did not have any effect. CT scan revealed a giant mass measuring 10×10×8 cm with uneven density in the left superior mediastinum which was heterogeneously enhanced by iv contrast (Fig. 1A). The mass wrapped the aorta and the left pulmonary artery and vein. The left lung was compressed. Multiple bone metastases were demonstrated by the X-ray and bone scan. Radical resection was unachievable and tumor biopsy was done. Morphological examination showed nests of primitive small round cells with islands of squamous epithelium and keratinization in the center suggesting a poorly differentiated carcinoma (Fig. 1B). Obvious necrosis and the lung invasion could also be noticed in the tumor. Pan-cytokeratin, p63, and NUT diffuse positivity on immunohistochemistry (Fig. 1C-E) and the break-apart positivity of the NUT probe by FISH (Fig. 1F) confirmed the final diagnosis of NMC. The child passed away one month after biopsy for the rapid procedure and also the lack of valid treatment strategies. Written informed consent was got from the child's parent.

- Tajima H, Hayashi Y, Maehara T, Morohoshi T, Imada T, Amano T, et al. Endobronchial hamartoma treated by an Nd:YAG laser. Rep Case Jpn J Surg. 1998;28:1078-80.
- Cosío BC, Villena V, Echave-Sustaeta J, de Miguel E, Alfaro J, Hernandez L, et al. Endobronchial hamartoma. Chest. 2002;122:202-5.
- Ucar N, Akpınar S, Aktas Z, Sipit T, Ozaydin E. Resection of endobronchial hamartoma causing recurrent hemoptysis by electrocautery and cryotherapy. Hippokratia. 2014;18:355-6.

Sinem Nedime Sökücü *, Cengiz Özdemir, Seda Tural Önrür

Yedekule Chest Disease and Thoracic Surgery Training and Research Hospital, Istanbul, Turkey

*Corresponding author.

E-mail address: sinemitmur@yahoo.com (S.N. Sökücü).

<https://doi.org/10.1016/j.arbres.2017.12.018>

0300-2896/

© 2018 SEPAR. Published by Elsevier España, S.L.U. All rights reserved.

Midline carcinoma was first reported in 1991 with the nomenclature of carcinoma with a translocation t(15;19).² French discovered the genetic feature with the presence of NUT gene rearrangement in 2003 and designated it as NMC in 2008.^{3,4} NMC has a wide age range from infancy to 78 years according to the literatures.¹ More than one hundred cases have been reported including about 40 pediatric cases.⁴⁻⁹ Most of the pediatric cases were above ten years old and the majority of them developed metastasis at diagnosis or in a short time after diagnosis and the most common metastasis site was bone and lymph node. The main complaint was a mass in the midline area with accompanying symptoms such as dyspnea and chest pain. The nosogenesis of NMC was still unknown. BRD-NUT oncoprotein was suggested to block the epithelial differentiation and promote the growth of tumor cells and thus derived the carcinogenesis.¹⁰ NMC depends on the pathological diagnosis. Typical morphological features include nests and sheets of undifferentiated small round cells with or without focal or prominent squamous differentiation in the core of the nests and fibrous cords in the mesenchymal stroma. Pan-cytokeratin, p63 and NUT diffuse positivity is very helpful on immunohistochemistry. Fluorescence in situ hybridization (FISH) can detect the BRD-NUT fusion which confirms the diagnosis. The genetic alteration include BRD4-NUT (70%), BRD3-NUT (6%), NSD3-NUT (only 6 cases reported), NUT-variant (the rest).^{1,11} Two unusual cases of 3-way chromosome translocations had also been reported.^{5,12} Unique immunohistochemical markers and genetic translocation make the diagnosis of NMC easier. FISH and monoclonal antibody for NUT have a high sensitivity and specificity and are recommended for the diagnosis of NMC. They should be considered in every poorly differentiated carcinoma in the midline structures. The prognosis is depressing with a median survival of 6.7 months.¹³ No treatment guideline has been established and the impossible radical resection in most cases and the lack of effective anticancer drugs make the tumor refractory to the treatment. Chemotherapy does not have a good response although combination chemotherapies were observed to have objective response to NMC to some extent in few cases.⁷ Luckily, together with the progress of target therapy in tumors with specific genetic alterations, small molecular inhibitors such as BET inhibitors and histone deacetylase inhibitors have improved the outcome and

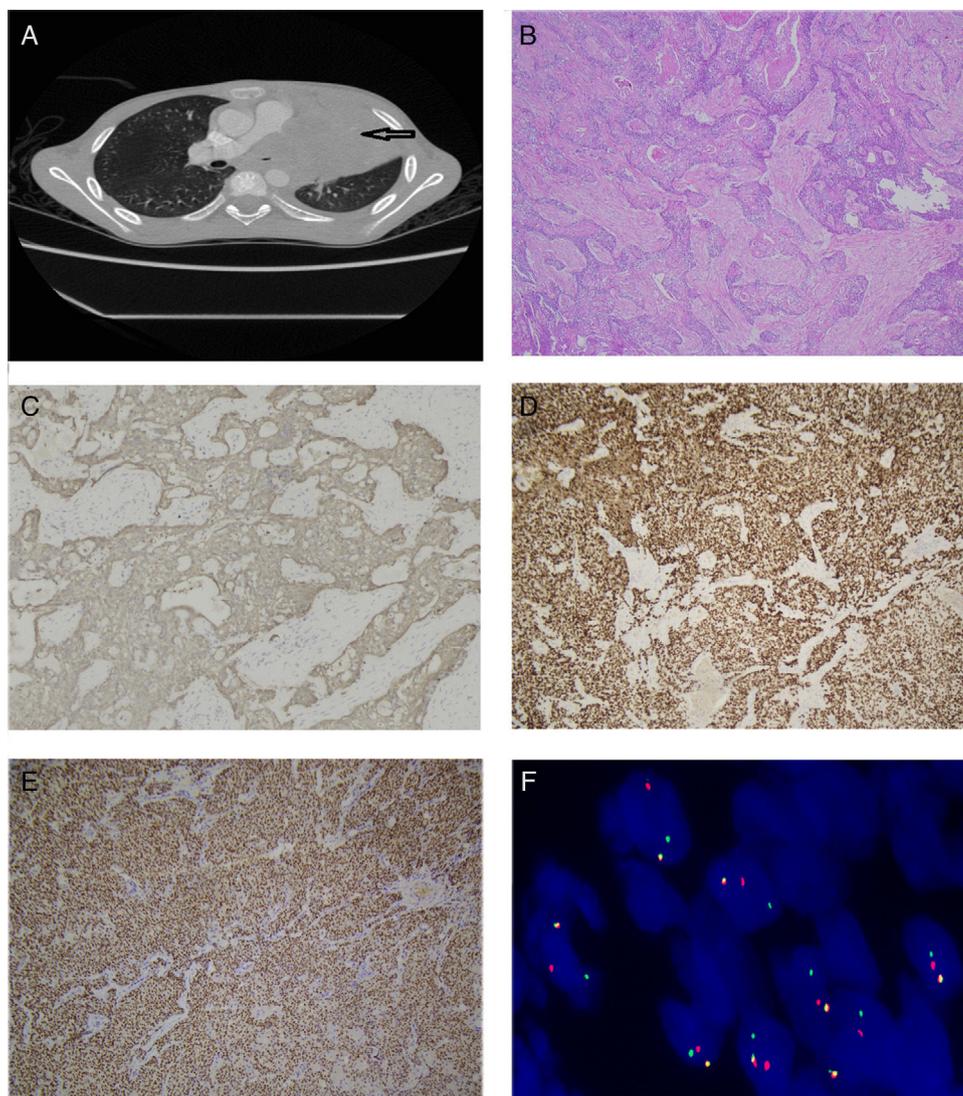

Fig. 1. (A) CT scan showed a giant mass in the left superior mediastinum (arrow). (B) Microscopic findings revealed nests of small round cells with scattered squamous epithelial differentiation in the center ($\times 50$). (C-E) Pancytokeratin ($\times 100$), p63 ($\times 100$), NUT ($\times 50$) were diffusely positive. (F) The NUT probe detected the break-apart positivity by FISH.

were still in the early clinical trials.¹⁴ What should be altered is that target therapy with BET inhibitors could change the cytopathologic and immunohistochemical features of the tumor cells and be deceivable in the estimation of tumor recurrence.¹⁵

In summary, we present an unusual case of NMC in a Chinese boy. NMC should be considered in the differential diagnosis of any undifferentiated carcinoma. The rapidly exacerbated course without effective therapy makes the prognosis dismal. The establishment of The International NUT Midline Carcinoma Registry in 2010 promoted the international cooperation and the clinical trial of target therapy was conducted which may bring the light of hope to this kind of patients.

Bibliografía

- Travis WD, Brambilla E, Burke AP, Marx A, Nicholson AG. WHO classification of tumours of the lung, pleura, thymus and heart. 4th edition Lyon: IARC; 2015. p. 229-31.
- Kees UR, Mulcahy MT, Willoughby ML. Intrathoracic carcinoma in an 11-year-old girl showing a translocation t(15;19). *Am J Pediatr Hematol Oncol.* 1991;13:459-64.
- French CA, Miyoshi I, Kubonishi I, Grier HE, Perez-Atayde AR, Fletcher JA. BRD4-NUT fusion oncogene: a novel mechanism in aggressive carcinoma. *Cancer Res.* 2003;63:304-7.
- French CA. Demystified molecular pathology of NUT midline carcinomas. *J Clin Pathol.* 2010;63:492-6. Epub 2008 Jun 13.
- Toretzky JA, Jenson J, Sun CC, Eskenazi AE, Campbell A, Hunger SP, et al. Translocation (11;15;19): a highly specific chromosome rearrangement associated with poorly differentiated thymic carcinoma in young patients. *Am J Clin Oncol.* 2003;26:300-6.
- French CA, Kutok JL, Faquin WC, Toretzky JA, Antonescu CR, Griffin CA, et al. Midline carcinoma of children and young adults with NUT rearrangement. *J Clin Oncol.* 2004;22:4135-9.
- Ueki H, Maeda N, Sekimizu M, Yamashita Y, Moritani S, Horibe K. A case of NUT midline carcinoma with complete response to gemcitabine following cisplatin and docetaxel. *J Pediatr Hematol Oncol.* 2014;36:e476-80.
- Maher OM, Christensen AM, Yedururi S, Bell D, Tarek N. Histone deacetylase inhibitor for NUT midline carcinoma. *Pediatr Blood Cancer.* 2015;62:715-7.
- Hellquist H, French CA, Bishop JA, Coca-Pelaz A, Propst EJ, Paiva Correia A, et al. NUT midline carcinoma of the larynx: an international series and review of the literature. *Histopathology.* 2017;70:861-8.
- French CA, Ramirez CL, Kolmakova J, Hickman TT, Cameron MJ, Thyne ME, et al. BRD-NUT oncoproteins: a family of closely related nuclear proteins that block epithelial differentiation and maintain the growth of carcinoma cells. *Oncogene.* 2008;27:2237-42.
- French CA, Rahman S, Walsh EM, Kühnle S, Grayson AR, Lemieux ME, et al. NSD3-NUT fusion oncoprotein in NUT midline carcinoma: implications for a novel oncogenic mechanism. *Cancer Discov.* 2014;4:928-41.
- Shatavi S, Fawole A, Haberichter K, Jaiyesimi I, French C. Nuclear protein in testis (NUT) midline carcinoma with a novel three-way translocation (4; 15; 19)(q13; q14; p13.1). *Pathology.* 2016;48:620-3.
- Bauer DE, Mitchell CM, Strait KM, Lathan CS, Stelow EB, Lüer SC, et al. Clinicopathologic features and long-term outcomes of NUT midline carcinoma. *Clin Cancer Res.* 2012;18:5773-9.

14. Stathis A, Zucca E, Bekradda M, Gomez-Roca C, Delord JP, de La Motte Rouge T, et al. Clinical response of carcinomas harboring the BRD4–NUT oncoprotein to the targeted bromodomain inhibitor OTX015/MK-8628. *Cancer Discov.* 2016;6:492–500.
15. Torre M, Qian X. Cytopathologic and immunophenotypic changes in NUT midline carcinoma after targeted therapy. *Cancer.* 2017;125:70.

Yangyang Ma^a, Jiayan Feng^a, Xianmin Xiao^b, Lian Chen^{a,*}

^a Department of Pathology, Children's Hospital Fudan University, Shanghai, China

^b Department of Surgery, Children's Hospital Fudan University, Shanghai, China

* Corresponding author.

E-mail address: doctchenlian@163.com (L. Chen).

<https://doi.org/10.1016/j.arbres.2017.09.010>
0300-2896/

© 2017 Published by Elsevier España, S.L.U. on behalf of SEPAR.