

Spontaneous Pneumomediastinum in Patients With COVID-19: A Case Series of Four Patients*



Neumomediastino espontáneo en pacientes con COVID-19: una serie de cuatro casos

Dear Editor,

SARS-CoV-2 disease (COVID-19) is an infection caused by a new emerging coronavirus, first detected in Wuhan, China, in December 2019. It has now become a pandemic and is posing a serious public health problem for almost all countries.¹ Typical radiological manifestations in patients with SARS-CoV-2 pneumonia consist of the presence of bilateral pulmonary opacities (both ground glass attenuations and consolidations) with a peripheral/subpleural distribution, often involving the posterior regions of both lungs specifically.^{2,3} A recent series of patients with COVID-19 indicated that 1% of patients may develop pneumothorax as a complication.⁴ Some sporadic cases of spontaneous pneumothorax and/or pneumomediastinum have been reported in patients with COVID-19 with varying outcomes, and it remains unclear whether these events are a potential indicator of worsening infection.^{5–8} In this paper, we describe 4 cases of spontaneous pneumomediastinum (SP) in patients with COVID-19.

These were 4 patients (58–65 years of age, 2 men and 2 women) who attended two hospitals in Madrid with fever and/or chest symptoms (cough, dyspnea and/or pain) during the months of March and April 2020, coinciding with the peak of the SARS-CoV-2 pandemic (COVID-19) that was ravaging Spain and, in particular, the Madrid region at the time. Tests for the detection of SARS-CoV-2 nucleic acid by polymerase chain reaction (RT-PCR) and a chest X-ray were performed in the emergency department in all 4 patients. RT-PCR was positive in all patients, and chest X-ray showed (also in all 4 cases) bilateral opacities suggesting infection.

Once admitted, treatment of SARS-CoV-2 infection started and other drugs (antipyretics, bronchodilators, corticosteroids, etc.) were used depending on the particular needs of each patient. All 4 patients required oxygen administration via nasal prongs or masks (simple or reservoir) during admission (before the onset of SP), but did not require mechanical ventilation. None of the four patients had a history of smoking and none had a previous history of pneumothorax, SP or lung disease. During admission, the course of the 4 patients was complicated by SP (unrelated to invasive procedures such as tracheal intubation or tracheotomy), which was not clinically suspected in any case, and first detected on chest X-ray in 3 patients and on computed tomography (CT) in 1 case in which pulmonary thromboembolism was suspected. Chest X-rays identified the presence of ectopic gas dissecting the tissues of the mediastinum and the neck (Fig. 1A–D). In 1 of the patients, CT revealed consolidations, traction bronchiectasis and the presence of gas dissecting the mediastinum, including the walls of both main bronchi, were observed (Fig. 1E–F). In another patient, CT revealed extensive crazy-paving opacities (association of ground glass attenuation opacities and pulmonary interstitial thickening) and a small

amount of gas in the prevascular mediastinal fat (Fig. 1G–H). The clinical course was favorable in 3 of the 4 cases; 1 patient died from infectious complications unrelated to SP (*Pseudomonas aeruginosa* pneumonia and *P. aeruginosa* and *Enterococcus faecalis* bacteremia). One of the patients with favorable progress was diagnosed with pulmonary thromboembolism on chest angio-CT (Fig. 1I). No SP required surgical treatment and all 4 cases were managed conservatively, with SP disappearing in radiological controls. Table 1 summarizes the most important clinical aspects of the 4 patients with SP.

One of the plausible mechanisms by which SP can occur in patients with COVID-19 is the diffuse alveolar damage that occurs in any severe pneumonia. Three of the 4 patients in our series had extensive bilateral pneumonia (involving all lobes in both lungs), while the other had less severe but also bilateral disease. According to a published score for quantifying the extent of SARS-CoV-2 pneumonia, 2 patients were “severe” and the other 2 were “moderate”.⁹ All 4 patients had intense repetitive episodes of dry cough; these episodes of cough are known to produce a sudden increase in distal airway pressure, causing alveolar rupture and secondary gas leakage to the peribronchovascular pulmonary interstitium, from where the air can dissect proximally, finally reaching the mediastinum. This phenomenon, called the “Macklin effect”, has been implicated as the cause of pneumomediastinum that appears in some closed thoracic lesions, asthma attacks, and Valsalva maneuvers.^{10,11} In some cases of pneumomediastinum caused by infectious processes, CT images of subpleural bullae or cysts have been described, but in the 2 patients in our series who underwent CT, no bullae, cysts, pulmonary emphysema or pneumothorax were detected. Pneumomediastinum (and pneumothorax) is a relatively common complication in patients undergoing mechanical ventilation, but our 4 cases had only received oxygen therapy via nasal prongs or masks prior to SP. Moreover, the patient with unfavorable progress required tracheal intubation 3 days after radiographic detection of SP, but on the first X-ray after intubation the pneumomediastinum was no longer observed. SP is a very rare complication of viral pneumonia. Some isolated cases associated with SARS pneumonia (severe acute respiratory syndrome), influenza A pneumonia (H1N1), and SARS-CoV-2 pneumonia have been published.^{5–8,12,13} No other possible causes of pneumomediastinum were detected in any the 4 patients in our series, for which reason we believe that they were caused by SARS-CoV-2 infection.

The exact mechanism by which SP occurs in SARS-CoV-2 pneumonia is unknown, and while SP is in principle considered a self-limiting condition that responds favorably to conservative therapeutic measures, the progress of these patients should be monitored for the possibility of pneumomediastinum-related cardiovascular and respiratory complications.¹⁴ Although this paper describes the largest series to date of SP in patients with COVID-19, more cases must be studied to determine its prognostic significance and, if it is identified as a marker of disease progression, specific therapeutic measures and recommendations must be established.

* Please cite this article as: Gorospe L, Ayala-Carbonero A, Ureña-Vacas A, Fra Fernández S, Muñoz-Molina GM, Arrieta P, et al. Neumomediastino espontáneo en pacientes con COVID-19: una serie de cuatro casos. Arch Bronconeumol. 2020;56:754–756.

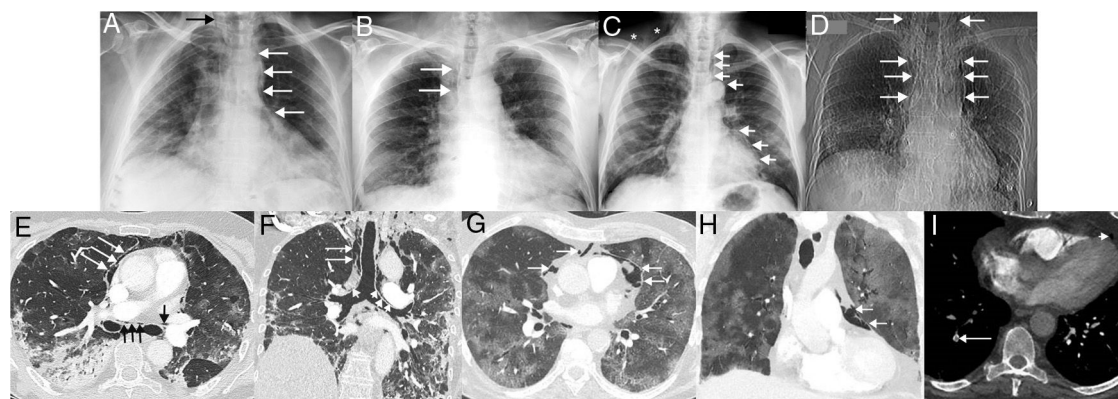

Fig. 1. (A) Posteroanterior chest X-ray in a 60-year-old woman admitted with bilateral SARS-CoV-2 pneumonia showing incidental pneumomediastinum (white arrows). Note the spread of gas to the soft tissue of the neck (black arrow). (B) Posteroanterior chest X-ray in a 62-year-old man admitted with bilateral SARS-CoV-2 pneumonia, who presented chest pain and dyspnea. Right paratracheal pneumomediastinum (arrows) is seen on the X-ray. (C) Posteroanterior chest X-ray in a 58-year-old man with bilateral SARS-CoV-2 pneumonia, who had an episode of chest pain and hypotension. On the X-ray, pneumomediastinum with pneumopericardium (arrow) and gas is seen in the soft tissue of the right supraclavicular region (asterisks). (D) Topogram (corresponding to a chest CT scan) of the only CT-diagnosed pneumomediastinum in a 64-year-old woman with bilateral SARS-CoV-2 pneumonia, who presented with chest pain and dyspnea. The topogram shows a large pneumomediastinum extending to the soft tissue of the neck (arrows). (E) Axial CT image of the chest (lung window) of the patient in image D confirming the presence of ectopic gas surrounding the main bronchi (black arrows) and dissecting the pericardium (white arrows). (F) Coronal chest CT image (lung window) of patient in image D in which air can be seen dissecting both main bronchi (short arrows) and right paratracheal fatty tissue (long arrows). (G) Axial chest CT image (lung window) of patient in image B confirming the presence of gas dissecting the pericardium (arrows). (H) Coronal chest CT image (lung window) of the patient in image B showing gas dissecting the pericardium (arrows). (I) Axial CT image of the chest (mediastinum window) of the patient in image B, identifying a defect in a subsegmental artery in the right lower lobe (long arrow). Note the presence of gas in pericardial fat (short arrow).

Table 1

Clinical characteristics of patients with COVID-19 and SP.

	Age (years)/sex (H/M)	Initial symptoms of COVID-19	Radiological extension (severity) of COVID-19 ^a	Treatment of COVID-19	Days from onset of COVID-19 to detection of SP	Radiological detection of SP (radiography vs CT; incidental vs expected)	Treatment of SP	Outcome (improvement vs worsening)
Patient 1	65/F	Fever, cough, dyspnea	Severe	Hydroxychloroquine, azithromycin	20	CT	Conservative	Improvement
Patient 2	60/F	Cough, dyspnea, chest pain	Severe	Hydroxychloroquine, lopinavir/ritonavir, tocilizumab, corticosteroids	12	X-ray	Conservative	Worsening ^b
Patient 3	62/M	Cough, fever, myalgia	Moderate	Hydroxychloroquine, azithromycin, lopinavir/ritonavir, tocilizumab	19	X-ray	Conservative	Improvement
Patient 4	58/M	Cough, fever, dyspnea	Moderate	Hydroxychloroquine, azithromycin, corticosteroids	18	X-ray	Conservative	Improvement

CT: computed tomography; F: female; M: male; SP: spontaneous pneumomediastinum.

^a Calculated according to the scale published in reference no. 9.

^b Not attributable to SP.

Conflict of interest

The authors state that they have no conflict of interest.

References

- Lv M, Luo X, Estill J, Liu Y, Ren M, Wang J, et al. Coronavirus disease (COVID-19): a scoping review. *Euro Surveill.* 2020;25:2000125. <http://dx.doi.org/10.2807/1560-7917.ES.15.2000125>.
- Yang W, Sirajuddin A, Zhang X, Liu G, Teng Z, Zhao S, et al. The role of imaging in 2019 novel coronavirus pneumonia (COVID-19). *Eur Radiol.* 2020;1–9. <http://dx.doi.org/10.1007/s00330-020-06827-4>.
- Yang Q, Liu Q, Xu H, Lu H, Liu S, Li H. Imaging of coronavirus disease 2019: a Chinese expert consensus statement. *Eur J Radiol.* 2020;127:109008. <http://dx.doi.org/10.1016/j.ejrad.2020.109008>.
- Chen N, Zhou M, Dong X, Qu J, Gong F, Han Y, et al. Epidemiological and clinical characteristics of 99 cases of 2019 novel coronavirus pneumonia in Wuhan, China: a descriptive study. *Lancet.* 2020;395:507–13. [http://dx.doi.org/10.1016/S0140-6736\(20\)30211-7](http://dx.doi.org/10.1016/S0140-6736(20)30211-7).
- Wang W, Gao R, Zheng Y, Jiang L. COVID-19 with spontaneous pneumothorax, pneumomediastinum and subcutaneous emphysema. *J Travel Med.* 2020;taaa062. <http://dx.doi.org/10.1093/jtm/taaa062>.
- Wang J, Su X, Zhang T, Zheng C. Spontaneous pneumomediastinum: a probable unusual complication of coronavirus disease 2019 (COVID-19) pneumonia. *Korean J Radiol.* 2020;21:627–8. <http://dx.doi.org/10.3348/kjr.2020.0281>.
- Sun R, Liu H, Wang X. Mediastinal emphysema giant bulla, and pneumothorax developed during the course of COVID-19 pneumonia. *Korean J Radiol.* 2020;21:541–4. <http://dx.doi.org/10.3348/kjr.2020.0180>.
- Zhou C, Gao C, Xie Y, Xu M. COVID-19 with spontaneous pneumomediastinum. *Lancet Infect Dis.* 2020;20:510. [http://dx.doi.org/10.1016/S1473-3099\(20\)30156-0](http://dx.doi.org/10.1016/S1473-3099(20)30156-0).
- Li K, Fang Y, Li W, Pan C, Qin P, Zhong Y, et al. CT image visual quantitative evaluation and clinical classification of coronavirus disease (COVID-19). *Eur Radiol.* 2020;1–10. <http://dx.doi.org/10.1007/s00330-020-06817-6>.
- Chassagnon G, Favelle O, Derogis V, Cottier J-P. Spontaneous pneumomediastinum due to the Macklin effect: less is more. *Intern Emerg Med.* 2015;10:759–61. <http://dx.doi.org/10.1007/s11739-015-1229-1>.
- Murayama S, Gibo S. Spontaneous pneumomediastinum and Macklin effect: overview and appearance on computed tomography. *World J Radiol.* 2014;6:850–4. <http://dx.doi.org/10.4329/wjr.v6.i11.850>.
- Hasegawa M, Hashimoto K, Morozumi M, Ubukata K, Takahashi T, Inamo Y. Spontaneous pneumomediastinum complicating pneumonia in children

- infected with the 2009 pandemic influenza A (H1N1) virus. Clin Microbiol Infect. 2010;16:195–9, <http://dx.doi.org/10.1111/j.1469-0691.2009.03086.x>.
13. Padhy AK, Gupta A, Aiyer P, Jhajhria NS, Grover V, Gupta VK. Spontaneous pneumomediastinum: a complication of swine flu. Asian Cardiovasc Thorac Ann. 2015;23:998–1000, <http://dx.doi.org/10.1177/0218492315585907>.
14. Zindah I, Bacha S, Daghfous H, Ben M'rad S, Merai S, Tritar F. Management of spontaneous pneumomediastinum in the adult: 14 cases and a review of the literature. Rev Pneumol Clin. 2010;66:163–6, <http://dx.doi.org/10.1016/j.pneumo.2009.08.003>.

Luis Gorospe^{a,*}, Ana Ayala-Carbonero^a,
 Almudena Ureña-Vacas^a, Sara Fra Fernández^b,
 Gemma María Muñoz-Molina^b, Paola Arrieta^c,
 Carlos Almonacid-Sánchez^c, Alejandro Ramos-Sánchez^d,
 Eta Filigheddu^d, Manuel Pérez-Fernández^d

^a Servicio de Radiodiagnóstico, Hospital Universitario Ramón y Cajal, Madrid, Spain

^b Servicio de Cirugía Torácica, Hospital Universitario Ramón y Cajal, Madrid, Spain

^c Servicio de Neumología, Hospital Universitario Ramón y Cajal, Madrid, Spain

^d Servicio de Medicina Interna, Hospital La Milagrosa, Madrid, Spain

* Corresponding author.

E-mail address: luisgorospe@yahoo.com (L. Gorospe).

Comorbidities and Mortality in Patients With COVID-19 Aged 60 Years and Older in a University Hospital in Spain



Comorbilidades y mortalidad en pacientes con COVID-19 de 60 años o mayores en un hospital universitario en España

Dear Editor,

The prevalence of comorbidity in Europe is high with a large proportion of patients aged 60 years and older presenting multiple chronic diseases.¹ The management of patients with several comorbidities is challenging due to their frailty and increased risk of mortality. This management is more complex when patients acquire an acute infectious disease. Patients infected with SARS-CoV-2 have different levels of severity of the COVID-19.² Most of them do not need hospital admission. However, there is a large number of patients that will need advanced care. Just as the necessity of hospitalized care increases with age, so does the prevalence of comorbidities.

The presence of comorbidities in patients hospitalized with COVID-19 is common and may negatively affect their prognosis.^{3–5} Previous studies have shown that pre-existing diabetes, cardiovascular or chronic kidney diseases can increase the risk of developing severe COVID-19⁶ whereas the increase in mortality was mostly associated with cardiovascular diseases. These studies, however, have not addressed patients older than 59 years, with this group being of special interest due to its high prevalence of comorbidities. Therefore, our main objective is to analyze whether the type of comorbidities increased the risk of hospital mortality in patients with COVID-19 aged 60 years and older treated at the PSMAR (Parc de Salut Mar) university hospital in Barcelona, Spain.

We performed a retrospective evaluation of prospectively collected data from the PSMAR clinical records. This study was approved by the Ethics Committee of PSMAR in 2020. We included patients ≥ 60 years who had been hospitalized and discharged (alive or dead) from COVID-19 between 23rd February and 12th May of 2020 in the PSMAR. The PSMAR batches four health centres serving a population of approximately 350,000 inhabitants. Included patients had a diagnosis of COVID-19 from the Minimum Basic Data Set that collects the diagnosis leading to admission, and up to 10 comorbidities per patient. Diagnoses are coded according to the International Classification of Diseases 10th edition. We confirmed that patients had a positive result on polymerase chain reaction testing of a nasopharyngeal sample and/or a clinically/radiologically diagnosis of COVID-19. Patients were not followed after discharge but COVID-19 related early

readmissions were considered as part of the COVID-19 course. Patients discharged alive directly from the emergency room were excluded.

We evaluated gender, age (60–74, 75–84, or ≥ 85 years), and the presence of the following comorbidities at the time of hospital admission: hypertension, heart failure, obesity, diabetes, chronic respiratory disease (chronic obstructive pulmonary disease or asthma), malignancy, chronic kidney disease (including kidney transplantation), and chronic liver disease. Mortality was recorded at hospital discharge.

After describing the clinical characteristics, we evaluated differences in the categories stratifying for those patients who died and those who did not using the Mann–Whitney's-*U* test or Chi-Square test. We used independent logistic regression models to estimate crude and adjusted odds ratios (aOR) of dying and its 95% confidence interval (95%CI) for each comorbidity adjusting by age and gender. All statistical tests were two-sided. *P* values less than .05 were considered statistically significant.

We included 834 COVID-19 patients aged 60 years and older. 53.5% were women, with an average age of 78.2 (SD=9.8) years, and hospital mortality of 23.5%. The prevalence of patients with at least one comorbidity was 81.9%. Hypertension was the most frequent (64.6%), followed by chronic kidney disease (29.3%), diabetes (28.1%), chronic respiratory disease (17.1%), heart failure (11.9%), obesity (6.6%), malignancy (5.4%), and chronic liver disease (2.3%).

As expected, patients who died were older in average (84 vs. 77 years; *P* < .001). There was not significant difference in mortality by gender (maleOR=0.89, 95%CI=0.65–1.23). An increase in age increased the risk of dying. Adjusted by gender, the OR (95%CI) were: <75 years=Reference; 75–85 years=2.67 (1.66–4.28); and >85 years=5.67 (3.60–8.93). Adjusted by age and gender, the aOR for hospital mortality was 2.79 (CI95%=1.96–3.95) and 1.60 (CI95%=1.01–2.55) for patients with chronic kidney disease and heart failure, respectively. Patients with malignancy (aOR=1.48, CI95%=0.75–2.94), chronic liver disease (aOR=1.24, CI95%=0.39–3.95), obesity (aOR=1.21, CI95%=0.60–2.45), and diabetes (aOR=1.19, CI95%=0.82–1.71) also presented higher aORs for dying than those without, although these results were not statistically significant. The presence of hypertension and chronic respiratory disease was not associated with hospital mortality (Fig. 1).

In our population of COVID-19 hospitalized patients aged 60 years and older, the presence of pre-existing comorbidities such as heart failure and chronic kidney disease was associated with an increased risk of hospital mortality. We also confirmed that COVID-19-related mortality increased with age. Conversely, we were not