these sites. Lymph node involvement in various locations accompanying the lung disease is usually more common in patients with HIV; this, however, and any other factor that would explain an associated immunosuppressive status were ruled out in our patient.

In our case, the radiographic study provided the key data, given the nonspecific nature of the initial symptoms. Bilateral pseudonodular lung lesions are similar to those observed in metastatic involvement ("cannonball metastasis"), however, the socioepidemiological characteristics of the patient led us to consider the presence of TB. These lung lesions have also been described in coinfections with other pathogens, such as cryptococcosis, although this is more typical in immunocompromised patients. In our case, in the absence of pulmonary symptoms, sputum had to be induced to confirm the suspected diagnosis.

In conclusion, TB can occur with concomitant involvement in different sites, even in immunocompetent patients. It must therefore be included in the differential diagnosis when nonspecific symptoms with characteristic radiological data are encountered, particularly in patients with certain socioepidemiological backgrounds.

References

- González-Martín J, García-García JM, Anibarro L, Vidal R, Esteban J, Blanquer R, et al. Documento de consenso sobre diagnóstico, tratamiento y prevención de la tuberculosis. Enferm Infecc Microbiol Clin. 2010;28:297e1–3020e.
- Casals M, Rodrigo T, Camprubí E, Orcau A, Caylà JA. Tuberculosis e inmigración en España. Revisión bibliográfica. Rev Esp Salud Publica. 2014;88:803–9.
- 3. Sánchez-Montalvá A, Salvador F, Molina-Morant D, Molina I. Tuber-culosis e inmigración. Enferm Infecc Microbiol Clin. 2018;36:446–55, http://dx.doi.org/10.1016/j.eimc.2017.10.006. Epub 2017 Dec 6.

- Situación de la tuberculosis en España en año 2014. Datos de la red internacional de vigilancia epidemiológica. Bol Epidemiol Sem. 2015;23 [consultado 15 Abr 2018]. Disponible en: http://revista.isciii.es/index.php/bes/article/view/961
- Verver S, Bwire R, Borgdorff MW. Screening for pulmonary tuberculosis among immigrants: estimated effect on severity of disease and duration of infectiousness. Int | Tuberc Lung Dis. 2001;5:419–25.
- Cardona PJ. Patogénesis de la tuberculosis y otras micobacteriosis. Enferm Infecc Microbiol Clin. 2018;36:38–46.
- Henry PH, Longo DL. Linfadenopatía y esplenomegalia. In: Longo DL, Fauci AS, Kasper DL, Jameson JL, Hauser SL, Loscalzo J, editors. Harrison. Principios de medicina interna, vol. I, 18.ª ed. México: McGraw-Hill Interamericana Editores; 2012. p. 465-7.
- Shafer RW, Kim DS, Weiss JP, Quale JM. Extrapulmonary tuberculosis in patients with human immunodeficiency virus infection. Medicine. 1991;70: 384–97.
- Sawai T, Nakao T, Koga S, Ide S, Yoshioka S, Matsuo N, et al. Miliary tuberculosis
 with co-existing pulmonary cryptococcosis in non-HIV patient without underlying diseases: a case report. BMC Pulm Med. 2018:18:6.

Elisabeth Gallardo Pérez, a Cristina Trasancos Escura, a.* Isabel Pacheco Tenza, a Ignacio Massa Navarrete^b

- ^a Servicio de Medicina Interna, Hospital Vega Baja de Orihuela, Alicante, Spain
- ^b Servicio de Radiología, Hospital Vega Baja de Orihuela, Alicante, Spain
- * Corresponding author.

E-mail address: c_trasancos@hotmail.com (C. Trasancos Escura).

1579-2129/

© 2018 SEPAR. Published by Elsevier España, S.L.U. All rights reserved.

Urinothorax and Chronic Renal Failure: A Rare Combination *



Urinotórax e insuficiencia renal crónica: una rara asociación

To the Editor,

Urinothorax, a rare cause of pleural effusion (PE), consists of the presence of urine in the pleural cavity. ^{1–10} It is generally associated with obstructive urinary disease or urinary tract lesion, causing accumulation of urine in the retroperitoneal space, which is filtered to the pleural cavity. Pleural fluid (PF) is usually a transudate, ipsilateral to the lesion. ^{2–9} We report a case of recurrent, difficult-to-manage urinothorax in a patient with stage 4 chronic renal failure, with no apparent obstructive urinary disease. We discuss the pathogenesis of this entity and underline the importance of recognizing this exceptional clinical picture, not previously described in the literature.

This was an 89-year-old man, non-smoker with a history of arterial hypertension, dyslipidemia, and stage IV chronic kidney disease, with atrophic left kidney due to left renal artery stenosis. He was receiving anticoagulation for chronic atrial fibrillation, and had undergone transurethral resection for benign prostatic hypertrophy, and pulmonary thromboembolism in 2015. He presented in the emergency room for progressive worsening of dyspnea and pain in the left hemithorax, without no previous fever or catarrh. Physical examination showed tachyarrhythmia without murmurs, and auscultation of the lungs revealed signs of left PE.

Chest X-ray showed PE occupying the lower two thirds of the hemithorax (Fig. 1). Laboratory tests showed 7000 leukocytes with 82.7% neutrophils; creatinine 2.15 mg/dl; total protein 5.56 g/dl; albumin 2.70 g/dl; LDH: 178 IU/l; and CRP: 18 mg/l. Ultrasound and computed tomography (CT) of the abdomen and pelvis showed no signs of hydronephrosis nor free liquid, and left kidney measuring 9 cm with irregular contour and atrophic appearance, and a small amount of peri-renal fluid. Renal Doppler showed intra-renal flows with increased resistance indices in both renal arteries, indicative of severe stenosis. Chest ultrasound showed moderate PE without septations, and a diagnostic and therapeutic thoracentesis was performed, yielding 1200 ml of cloudy, amber-colored PF, smelling of urine. The PF protein/serum protein ratio was 0.69 and the PF LDH/serum LDH ratio was 0.7, confirming the presence of exudate; pH was 7.11. Creatinine in PF was 3.4 mg/dl, with PF creatinine/serum creatinine ratio of 1.58, confirming the suspicion of urinothorax. Microbiological cultures and cytology were negative. Thoracentesis and Pleur-evac® were performed 5 times in the following 2 months due to recurrent PE. An intravenous dose of rifampicin was administered, and the PF drained by the Pleurevac® was confirmed to be copper-colored, so a tunneled pleural catheter was implanted, which remained in place for 2 months, requiring 2 changes of the recipient every week. The patient died of multiple comorbidities and kidney failure not resolved by dialysis.

The first case of urinothorax was described in 1968 by Corriere et al.¹ and since then less than 100 reported cases have been reported worldwide. A recent systematic review includes 78 cases.⁸ Urinothorax is probably underdiagnosed because of its low index of suspicion as a cause of PE.⁴ Patients with a history of urinothorax usually present with obstructive disease or lesion of the urinary tract,^{1–9} most frequently benign prostatic hyperplasia, hydronephrosis due to acute obstructive lithiasis, bladder

 [☆] Please cite this article as: Molina V, Chiner E, Arlandis M, Bañes S.
Urinotórax e insuficiencia renal crónica: una rara asociación. Arch Bronconeumol.
2019:55:105–106.

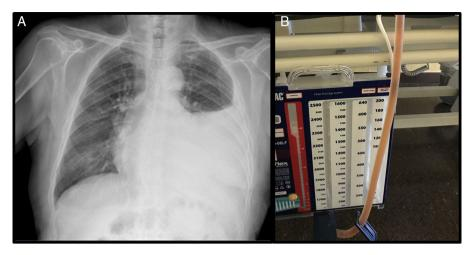

Fig. 1. (A) Rifampicin-stained pleural fluid. (B) Chest X-ray showing a pleural effusion occupying the lower two thirds of the left hemithorax.

cancer, nephrostomy tube, renal biopsy, etc. The leak in the urinary tract causes extravasation of urine into the pleural space, with or without the previous formation of retroperitoneal urinoma. Urinothorax can be ipsilateral to the renal lesion, although in some occasions it can be bilateral, or even contralateral.^{8,9} Three mechanisms are involved in its pathogenesis³: the rupture of a urinoma and passage of urine into the pleural space via a fistula; absorption of a urinoma by subdiaphragmatic lymph nodes; or the passage of urine through anatomical defects in the diaphragm. The urinothorax of our patient differs from the cases published due to the absence of a clear history of hydronephrosis caused by obstructive urinary disease or lesion. However, renal artery stenosis is a potential cause of renal atrophy and pyelocalvceal dilation, which can increase intra-renal pressure. 11,12 In our case, urinothorax may be explained by an atrophic left kidney and chronic advanced renal failure, and spontaneous extravasation of urine, with leakage through the peri-renal tissue and fascia, passing directly through the diaphragm to the pleural cav-

Urinothorax often has an amber color and urine-like smell, and from a biochemical point of view displays characteristics of transudate with a pH < 7.3 and low protein and glucose ratios, $^{6.7}$ although in some cases, high levels of LDH lead it to be classified as false exudate.^{2–8} The main parameter accepted for the confirmation of a diagnosis of urinothorax is a PF creatinine/serum creatinine ratio greater than 1.3,4,7 Other tests that help us to diagnosis this entity are contrast-enhanced CT and intravenous urography, that can detect urinomas and extravasation to the retroperitoneum.² Renal scintigraphy with radiotracers such as ^{99m}Tc DTPA or ^{99m}Tc MAG3, reveal the connection between the retroperitoneum and the pleural space.^{2,10} We can also use dyes such as methylene blue, indigo carmine or, as in our case, rifampicin, that stain the PF immediately after it is injected intravenously. Regarding treatment, removing the urinary tract obstruction will lead to progressive resolution of the PE without the need for drainage, 3,4,8 but this approach is indicated only in highly symptomatic patients with massive PE.

However, in patients with chronic renal failure, atrophic kidneys, and no clear obstructive disease, therapy can be very complicated, requiring the use of palliative treatments.

References

- 1. Corriere JN, Miller WT, Murphy JJ. Hydronephrosis as a cause of pleural effusion. Radiology. 1968;90:79–84.
- 2. Wei B, Takayama H, Bacchetta MD. Urinothorax: an uncommon cause of pleural effusion. Respir Med CME. 2009;2:179–80.
- Garcia-Pachón E, Romero S. Urinothorax: a new approach. Curr Opin Pulm Med. 2006;12:259–63.
- Garcia-Pachón E, Padilla I. Urinothorax: case report and review of the literature with emphasis on biochemical diagnosis. Respiration. 2004;71:533–6.
- Calvache M, Pomares Amigó X. Urinotórax: ¿siempre un trasudado pleural? Arch Bronconeumol. 2008;44:286.
- **6.** Ralston MD, Wilkinson RH Jr. Bilateral urinothorax identified by technetium-99m DPTA renal imaging. J Nucl Med. 1986;27:56–9.
- 7. Toubes ME, Lama A, Ferreiro L, Golpe A, Álvarez-Dobaño JM, González-Barcala FJ, et al. Urinothorax: a systematic review. J Thorac Dis. 2017;9:1209–18.
- 8. Dimitriadis G, Tahmatzopoulos A, Kampantais S, Loannidis S, Radopoulos D, Katsikas V. Unilateral urinothorax can occur contralateral to the affected kidney. Scand J Urol. 2013;47:242–3.
- Light RW, Macgregor MI, Luchsinger PC, Barr WC Jr. Pleural effusions: the diagnostic separation of trasudates and exudates. Ann Intern Med. 1972;77:507–13.
- Stark DD, Shades JG, Baron RL, Koch DD. Biochemical features of urinothorax. Arch Intern Med. 1982;142:1509–11.
- 11. Juncos LI, Textor S. Current approaches to atherosclerotic obstructive renal artery stenosis. Ther Adv Cardiovasc Dis. 2015;9:153–7.
- Gupta R, Assiri S, Cooper CJ. Renal artery stenosis: new findings from the CORAL trial. Curr Cardiol Rep. 2017;19:75.

Virginia Molina, Eusebi Chiner,* Mar Arlandis, Sandra Vañes

Servicio de Neumología, Hospital Upl, Sant Joan d'Alacant, Alicante, Spain

* Corresponding author.

E-mail address: echinervives@gmail.com (E. Chiner).

1579-2129/

© 2018 SEPAR. Published by Elsevier España, S.L.U. All rights reserved.