### CASE REPORTS

# Surgical Treatment for Compensatory Hyperhidrosis in Adie Syndrome

M. Serra Mitjans,<sup>a</sup> M.A. Callejas Pérez,<sup>b</sup> J. Valls Solé,<sup>c</sup> R. Grimalt Santacana,<sup>d</sup> M. Rubio Garay,<sup>b</sup> and M. Iglesias Sentís<sup>b</sup>

<sup>a</sup>Servicio de Cirugía Torácica, Hospital Mútua de Terrassa, Terrassa, Barcelona, Spain. <sup>b</sup>Servicio de Cirugía Torácica, Hospital Clínic, Barcelona, Spain. <sup>c</sup>Servicio de Neurología, Hospital Clínic, Barcelona, Spain. <sup>d</sup>Servicio de Dermatología, Hospital Clínic, Barcelona, Spain.

Ross syndrome is characterized by a triad of tonic pupil, areflexia and segmental hypohidrosis. Hypohidrosis may be accompanied by contralateral hyperhidrosis, probably due to a compensatory mechanism. We report a case of Ross syndrome with socially disabling left-sided hyperhidrosis. Sympathectomy of the second and third thoracic ganglia was performed with satisfactory results. With excellent results in primary hyperhidrosis and very low morbidity, thoracic sympathectomy is the definitive treatment for hyperhidrosis.

Key words: Hyperhidrosis. Adie pupil. Sympathectomy.

Tratamiento quirúrgico de la hiperhidrosis compensadora en el síndrome de Adie

La tríada consistente en pupila tónica de Adie, arreflexia osteotendinosa e hipohidrosis segmentaria se conoce como síndrome de Ross. La hipohidrosis puede ir acompañada de un exceso de sudación en el hemicuerpo contralateral. Esta hiperhidrosis es probablemente debida a un mecanismo de compensación. En este artículo presentamos el caso de un paciente con síndrome de Ross cuyo motivo de consulta fue hiperhidrosis socialmente incapacitante en el hemicuerpo izquierdo. El paciente fue intervenido quirúrgicamente, realizándose una simpatectomía del segundo y tercer ganglios torácicos con resultados clínicamente satisfactorios. La simpatectomía torácica es un tratamiento definitivo de la hiperhidrosis, con unos resultados excelentes en la hiperhidrosis primaria y un muy bajo índice de morbilidad.

Palabras clave: Hiperhidrosis. Pupila de Adie. Simpatectomía.

## Introduction

Tonic pupil syndrome, described by Adie in 1932,<sup>1</sup> consists of benign ophthalmoplegia, which may present in isolation, leading to accommodation impairment, or in association with other neurological defects. Iridoplegia coexisting with hypo- or areflexia is known as Holmes-Adie syndrome, whereas the triad consisting of tonic pupil, areflexia, and segmental hypohidrosis is known as Ross syndrome.<sup>3</sup> These syndromes can also be associated with other alterations of the autonomic nervous system such as orthostatic hypotension or vasovagal syncope.<sup>4-7</sup>

Hospital Mútua de Terrassa. Cirugía Torácica. Pza. Dr. Robert, 5. 08221 Terrassa. Barcelona. España. E-mail: 30598msm@comb.es While hypohidrosis causes little discomfort, patients frequently complain of contralateral hyperhidrosis which is probably due to a compensatory mechanism. We report the case of a man with socially incapacitating left-sided hyperhidrosis associated with Ross syndrome. The patient underwent a sympathectomy of the third thoracic ganglion with satisfactory results.

#### **Clinical Observation**

A 25-year-old male reporting no use of tobacco, alcohol, or street drugs and with an unremarkable medical history complained of craniofacial hyperhidrosis and shoulder hyperhidrosis of 6 years' duration. His profuse sweating caused evident social distress, manifested by efforts to hide the constant wetness of his left side by wearing loose-fitting clothes.

The marked distinction between left-sided facial hyperhidrosis and right-sided hypohidrosis was immediately apparent to inspection, with vertical midline demarcation. The

Correspondence: Dra. M. Serra Mitjans.

Manuscript received May 8, 2003. Accepted for publication May 20, 2003.

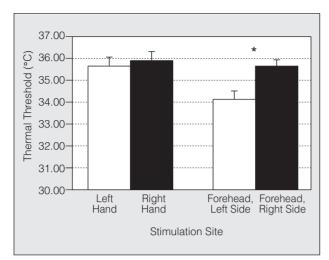

Figure 1. Means and standard deviations of thermal threshold analysis for the forehead and hand. \*Significant differences.

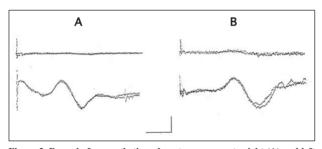

Figure 2. Record of sympathetic sudomotor response to right (A) and left (B) median nerve stimulus in the right hand (upper tracing) and in the left (lower tracing). Note the absence of right palmar response to both stimuli, characteristic of efferent dysfunction in the somato-sympathetic reflex circuit. The same results were obtained by supraorbital stimuli in both sides. Horizontal calibration: 1 second; vertical calibration: 1 mV.

skin on the right side of the face and hand was dry whereas the left side was shiny and wet. Differences between the 2 sides were less accentuated in the lower extremities.

Physical examination showed the right pupil to be unresponsive to light. The left pupil's response was normal. No other alterations in cranial nerve or in autonomic nerve

TABLE	
Trigeminofacial Reflexes	

Blink Reflex	Right	Left
Recording of response in the orbicular muscle		
of the eyelid		
Right supraorbital stimulus		
R1 ipsilateral	10.5	
R2 ipsilateral	34.8	
R2 contralateral		36.2
Left supraorbital stimulus		
R1 ipsilateral		10.7
R2 ipsilateral		35.0
R2 contralateral	35.9	
Mandibular reflex		
Recording of response in the masseter muscle		
(mechanical stimulus)	5.8	5.8

function was observed. However, deep tendon reflexes were absent in the upper and lower extremities.

Nuclear magnetic resonance of the brain was normal thus ruling out possible vascular and compressive lesions. An electrophysiologic brainstem function test and a sweat test of sympathetic skin response were performed.

Trigeminofacial reflexes were unaltered, with normal latency and amplitude in blink and jaw reflexes (Table). However, the current perception threshold score of the right supraorbital nerve was twice that of the left (6 to 3 mA). A thermal threshold analysis using Thermotest (Somedic, Stockholm, Sweden) equipped with a 6.2 cm rectangular Peltier probe was performed to better detect right-left side differences in perception of pain caused by heat. The mean thermal threshold was significantly greater in the right side of the face compared to the left although no difference was observed in the hands (Figure 1).

The sweat test indicated that right hand response was absent to ipsi- and contralateral median nerve stimuli as well as to supraorbital nerve stimuli (Figure 2). In contrast, left hand response was normal.

The patient underwent a sympathectomy of the second and third thoracic ganglia by means of video-assisted thermocoagulation. He was discharged on day 2 postintervention with no complications and with an evident improvement in hyperhidrosis.

#### Discussion

Adie pupil is essentially a clinical diagnosis. Pupillary hypofunction manifests as slow pupil constriction followed by gradual dilation lasting minutes or even hours. The incidence peaks between the third and fifth decades with no significant differences between the sexes. Adie pupil is unilateral in 90% of cases.

It is believed that the pathophysiology underlying Adie pupil is post-ganglionic denervation of parasympathetic cholinergic fibers between the ciliary ganglion and the iris and aberrant reinnervation of the iris through fibers destined for the ciliary muscle. Diagnosis is established upon obtaining an intense and rapid pupillary constriction by instilling a solution of 2.5% methacholine and 0.125% pilocarpine at.

Ross syndrome patients can present bilateral Adie pupil in half of cases. Moreover, up to 50% of Holmes-Adie syndrome patients present asymptomatic hypohidrosis. It is therefore possible that these syndromes constitute a single entity with various types of presentation.<sup>4</sup> Onset of hyporeflexia in Holmes-Adie syndrome is progressive, bilateral, and symmetric and is not accompanied by motor or sensory alterations. Although the pathophysiology of areflexia is not clear, it has been suggested that the explanation may lie in presynaptic degeneration of dorsal root fibers, which transmit afferent impulses to anterior horn cells.<sup>4</sup>

Hypohidrosis in Ross syndrome patients is usually segmental with progressive onset and is probably due to the degeneration of postganglionic sympathetic fibers leading to the sweat glands. An efferent pathway alteration of the sympathetic sweat gland response, which was demonstrated in the neurophysiological test of our patient, is consistent with that hypothesis. In other cases this alteration has been demonstrated by the absence of sweat gland response after subcutaneous injection of pilocarpine.<sup>8</sup>

Compensatory hyperhidrosis in Ross syndrome has been described,<sup>3,9</sup> though its pathophysiology is still unknown. Hyperhidrotic reactions may be observed in patients with lesions in the peripheral nervous system, such as peripheral axonopathies,<sup>10</sup> or in the central nervous system, as with Wallenberg syndrome.<sup>11</sup> In all such cases, hyperhidrosis is interpreted as an exaggerated reaction of sweat glands that remain undamaged.

Few cases of patients treated for compensatory hyperhidrosis are described in the literature. Our patient sought treatment due to social and occupational problems deriving from hyperhidrosis. The treatment of choice was video-assisted thoracoscopic sympathectomy.<sup>12</sup> Other therapeutic options are iontophoresis<sup>13</sup> and local instillation of botulinum toxin type A,<sup>14</sup> two treatments that are free of side affects, although the resulting improvement is usually partial and transitory and treatment itself is relatively uncomfortable. Iontophoresis involves the application of weekly maintenance doses while the effect of botulinum toxin usually lasts from 3 to 6 months. Thoracic sympathectomy is the definitive treatment for hyperhidrosis: results are excellent in primary hyperhidrosis<sup>15</sup> and the morbidity rate is very low. Our patient was discharged 48 hours after intervention and returned to work within a few weeks.

#### REFERENCES

 Adie WJ. Tonic pupil and absent tendon reflexes a benign disorder sui generis: its complete and incomplete forms. Brain 1932;55:98-113.

- Holmes G. Partial iridoplegia associated with symptoms of other disease of the nervous system. Trans Ophtalmol Soc UK 1931;51:209-28.
- Ross AT. Progressive selective sudomotor denervation: a case with coexisting Adie's syndrome. Neurology 1958;8:809-17.
- Weller M, Wilhelm H, Sommer N, Dichgans J, Wietother H. Tonic pupil, areflexia, and segmental anhidrosis: two additional cases of Ross syndrome and review of the literature. J Neurol 1992; 239:231-4.
- Johnson RH, McLellan DL, Love DR. Orthostatic hypotension and the Holmes-Adie syndrome: a study with two patients with baroreceptor block. J Neurol Neurosurg Psychiatry 1971;34:562-70.
- Hedges TR, Gerner EW. Ross' syndrome (tonic pupil plus). Br J Ophtalmol 1975;59:387-91.
- Bacon PJ, Smith SE. Cardiovascular and sweating dysfunction in patients with Holmes-Adie's syndrome. Eur Neurol 1980;19:390-5.
- Wolfe GI, Galetta SL, Teener JW, Katz JS, Bird SJ. Site of autonomic dysfunction in a patient with Ross' syndrome and postganglionic Horner's syndrome. Neurology 1995;45:2094-6.
- Spector RH, Bachman DL. Bilateral Adie's tonic pupil with anhidrosis and hyperthermia. Arch Neurol 1984;41:342-3.
- McLeod JG. Autonomic dysfunction in peripheral nerve disease. In: Bannister R, editor. Autonomic failure. Oxford: Oxford University Press, 1989; p. 607-23.
- Rousseaux M, Hurtevent JF, Benaim C, Cassim F. Late contralateral hyperhidrosis in lateral medullary infarcts. Stroke 1996;27:991-5.
- Landreneau RJ, Mack HJ, Hazelrigg SR, Dowling RD, Acuff TE, Magee MJ, et al. Video-assisted thoracic surgery: basic technical concepts and intercostal approach strategies. Ann Thorac Surg 1992;54:800-7.
- 13. Reinauer S, Schauf G, Holzle E. Ross syndrome: treatment of segmental compensatory hyperhidrosis by a modified iontophoretic device. J Am Acad Dermatol 1993;28:308-12.
- Bergmann I, Dauphin M, Naumann H, Flachenecker P, Mullges W, Koltzenburg M, et al. Selective degeneration of sudomotor fibers in Ross syndrome and successful treatment of compensatory hyperhidrosis with botulinum toxin. Muscle & Nerve 1998;21: 1790-3.
- 15. Edmondson RA, Banerjee AK, Rennie JA. Endoscopic transthoracic sympathectomy in the treatment of hyperhidrosis. Ann Surg 1992;215:289-93.